

Lymphomatoid contact dermatitis: the importance of its diagnosis, treatment and follow up

Abstract

Contact dermatitis is a frequent, pruritic/itchy inflammatory dermatosis, caused by external agents in contact with the skin. It represents 4 to 7% of all dermatological appointments, besides being one of the main occupational diseases. The lymphomatoid contact dermatitis (LCD), described by Gom�s Orbaneja in 1976, is defined as a particular form of allergic, persistent and chronic contact dermatitis, with clinical and/or histopathological characteristics similar to cutaneous lymphoma. The purpose of this article is to describe a case of LCD showing the necessity to be attentive to its diagnosis and prescribe the therapeutics to control its dermatological lesions efficiently.

Keywords: lymphomatoid contact dermatitis, patch test, pruritic, ethylenediamine, CD4-positive cells

Volume 2 Issue 2 - 2018

Carolina Forte Amarante, Beatriz Lopes Ferraz Elias, M�rcia Lanzoni de Alvarenga Lira, F�tima Maria de Oliveira Rabay
University of Taubat�, Brazil

Correspondence: Carolina Forte Amarante, Rodrigo Fernando Grillo Avenue, room 609; Jardim dos Manac�s, Araraquara, S�o Paulo country, Brazil, Zip code 14801-534, Email carol_amarante88@hotmail.com

Received: February 18, 2018 | **Published:** April 04, 2018

Introduction

LCD, described by Gom�s Orbaneja in 1976, is defined as a particular form of chronic and persistent allergic contact dermatitis, with clinical and/or histopathological characteristics similar to cutaneous lymphoma.^{1,2}

This type of contact dermatitis is part of the spectrum of skin lymphomatoid hyperplasias also known as pseudolymphomas¹⁻³ which are formed of lymphoproliferative reactive processes of T or B cells resulting from a variety of causes.² Several allergens such as gold, nickel, glutaraldehyde, ethylenediamine and N-isopropyl-N9-phenyl-phenylenediamine (IPPD) have been described as a trigger factor of LCD¹⁻⁷ having as its main and most accepted immunological mechanism the delayed hypersensitivity, Gell and Coombs type IV with the sensitization of T-cells.

From the histopathological point of view, the findings between cutaneous lymphomas and pseudolymphomas can be indistinguishable.^{1,2} The absence of acanthosis, presence of prominent epidermotropism, deep lymphocytes monomorphic infiltrate, monoclonality in the genic rearrangement and destruction of the skin adnexals are findings that suggest a real cutaneous lymphoma of T cells. Alternatively, the findings of epidermic spongiosis or spongiotic micro-vesicles are more associated with LCD. This being so, the

definitive diagnosis is performed from the correlation of clinical history data, histopathology and immunohistochemistry, in addition to the positive contact test.¹

Case report

A 66 year-old-man presented with erythematous to violaceous nodules and plaques on his face, anterior chest and posterior cervical region for three years (Figure 1) (Figure 2). He works as a fork lift.

The histopathological exam from a biopsy of his face showed acanthosis with a granular layer thickened in some parts of epidermis or even absent, focal parakeratosis, moderate spongiosis, and exocytose of typical lymphocytes and focal superficial necrosis of epidermis. There was moderate lymphocytic infiltrate around superficial vessels. The diagnosis was compatible with eczematous dermatitis (Figure 3).

Immunohistochemical panel of the lymphoid infiltrate did not show malignant criteria. The contact test was strongly positive for potassium dichromate and nickel sulfate, and positive for Peru Balsam, cobalt chloride, (MIX) and PPD (MIX) perfume.

The patient was advised to keep distance from suspected substances and dark clothing and was mometasone prescribed. After 2months, the patient returned showing only a residual hyperchromia (Figure 4) (Figure 5).

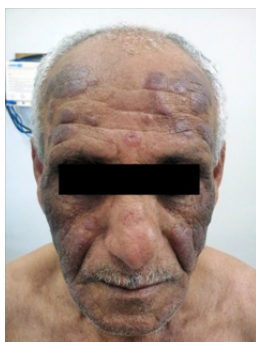

Figure 1 Erythematous to violaceous nodules and plaques on the face.

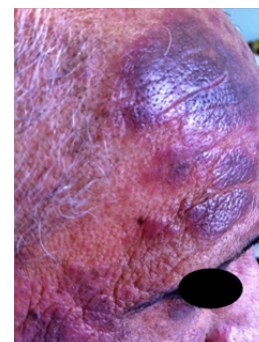

Figure 2 Close-up picture reveals details of the lesions.

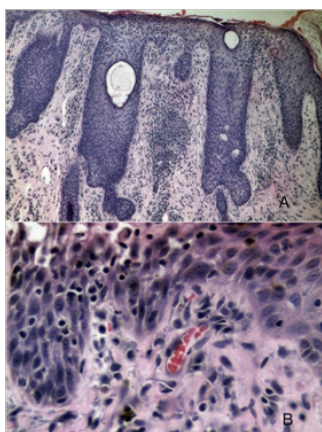

Figure 3 (A) BK: HE 100x. Epidermis show focuses of spongiosis, lymphocyte exocytosis, hypogranulosis and parakeratosis. There is a superficial moderate perivascular lymphomononuclear inflammatory infiltrate. (B) Image 002: HE 400x. Superficial Necrosis of the epidermis, spongiosis and exocytosis of lymphocytes.

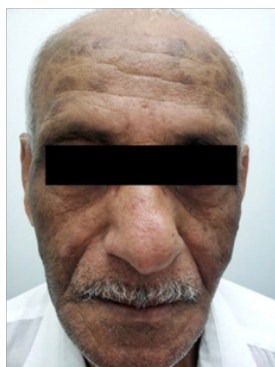

Figure 4 After treatment.

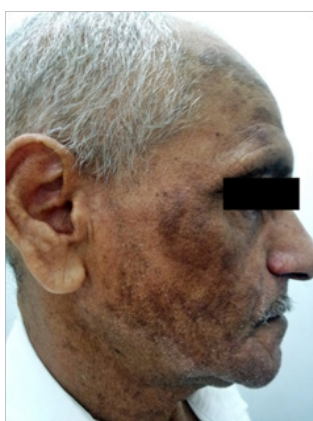

Figure 5 Residual hyperchromia.

Discussion

LCD has a chronic nature, benign at first, but its diagnosis is challenging due to the difficulty in finding the particular allergenic substance. Allergic contact dermatitis can be clinically and/or histologically similar to cutaneous lymphoma.¹⁻⁹

It manifests clinically as erythematous, violaceous or brownish plaques or nodules which can coalesce when associated to pruritus.¹⁻⁶ Psoriatic like erythroderma can occur.³ The finding of atypical CD4-positive cells in the epidermis may suggest mycosis fungoides. However, alterations in the epidermis, such as spongiosis, are findings in favor of LCD.⁸ In spite of being a benign disease at first, individuals need to be vigilant towards its progression to a cutaneous lymphoma, as if the aggression persists; there is a possibility of abnormal mitosis of the T-lymphocytes involved in the pathogenesis of the disease.⁹

Conclusion

In conclusion, we reported a case of LCD with a clinical picture that resembled lymphoma, but the histopathological exam with immunohistochemical analysis helped to exclude this and favoured a diagnosis of a spongiotic process.

Acknowledgments

None.

Conflicts of interest

The author declared that there are no conflicts of interest.

References

1. Narganes LMV, Sambucety OS, Gonzalez IR, et al. Lymphomatoid dermatitis caused by contact with textile dyes. *Contact Dermatitis*. 2013;68(1):64–64.
2. Morán CM, Sanz-Muñoz CS, Callaghan M, et al. Lymphomatoid contact dermatitis. *Contact Dermatitis*. 2009;60:53–55.
3. Ploysangam T, Breneman DL, Mutasim DF. Cutaneous pseudolymphomas. *J Am Acad Dermatol*. 1998;38(6 Pt 1):877–898.
4. Evans AV, Banerjee P, McFadden JP, Calonge E. Lymphomatoid contact dermatitis to para-tertyl-butyl phenol resin. *Clin Exp Dermatol*. 2003;28(3):272–273.
5. Giliam AC, Wood GS. Cutaneous Lymphoid Hyperplasias. *Semin Cutan Med Surg*. 2000;19(2):133–141.
6. Conde-Taboada A, Rosón E, Fernández-Redondo V, et al. Lymphomatoid contact dermatitis induced by gold earrings. *Contact Dermatitis*. 2007;56(3):179–181.
7. Calzavara-Pinton P, Capezzera R, Zane C, et al. Lymphomatoid allergic contact dermatitis from para-phenylenediamine. *Contact Dermatitis*. 2002;47(3):173–174.
8. Marlière V, Barry MB, Doutre AS, et al. Lymphomatoid contact dermatitis caused by isopropyl-diphenylenediamine: Two cases. *J Allergy Clin Immunol*. 1998;102(1):152–153.
9. Abraham S, Braun RP, Matthes T, et al. A follow-up: previously reported apparent lymphomatoid contact dermatitis, now followed by T-cell prolymphocytic leukaemia. *Br J Dermatol*. 2006;155(3):627–644.