

A peck of affection or a peck of aggression: case report of an eye injury due to the black-naped oriole

Abstract

To highlight the potential dangers of Black-naped Orioles in urban Singapore. A patient encountered the wild Black-naped Oriole in his backyard and attempted to tame the bird. The bird attacked the patient and caused injury to the eye. He presented to the Accident and Emergency department with a corneal epithelial defect in the left eye. The injured eye was treated with topical antibiotics and lubricants, subsequently recovering without any long-term sequelae.

Keywords: black-naped oriole, Singapore, corneal epithelial defect, ocular trauma, bird

Volume 6 Issue 1 - 2017

Tyson Chan, Sanjay Srinivasan

Department of Ophthalmology and Visual Sciences, Khoo Teck Puat Hospital, Singapore

Correspondence: Sanjay Srinivasan, Khoo Teck Puat Hospital, 90 Yishun Central, Singapore 768828, Tel 6555 8000, Email sanjay.srinivasan@alexandrahealth.com.sg

Received: October 25, 2016 | **Published:** January 27, 2017

Introduction

Black-naped Orioles are distinctive black and golden-yellow medium-sized birds with a pinkish bill. They are known to breed in Singapore frequently spotted in forest canopies, mangroves, and cultivated urban landscapes such as gardens, parks, and residential housing estates.^{1,2}

Case presentation

A 49 year old Chinese male was in his backyard when he heard the lilting and fluid call of a nearby bird. Investigating the sound, he chanced upon a juvenile Black-naped Oriole (Figure 1). In his attempt to examine the bird, the bird's bill attacked the patient's left eye causing severe pain and tearing. The pain persisted and he presented for consultation at the Accident and Emergency Department. On initial examination, unaided visual acuity was 6/6 in the right eye and 6/18 in the left eye (Figure 2). The left eye showed a 5.6 x 3mm corneal epithelial defect with conjunctival injection, while the fellow eye was normal. The anterior chamber was deep and quiet with a normal intraocular pressure in both eyes.



Figure 1 Picture of the Black-naped Oriole (*Oriolus chinensis*) which attacked our patient.

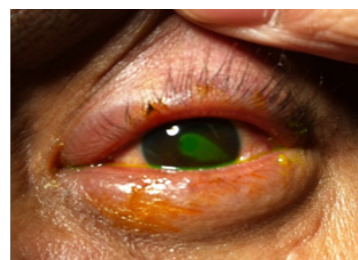

Figure 2 The patient's left eye at presentation. Fluorescein stain showing a corneal epithelial defect.

Dilated fundus examination was unremarkable bilaterally. His left eye was treated with moxifloxacin 0.5% eye drops four times a day, atropine sulphate 1% eye drops twice daily, preservative free lubricants hourly with vidisic™ gel once every night. He was given oral paracetamol 500mg and codeine phosphate 30mg and an IM tetanus toxoid injection 0.5mL by the emergency department. A day after the injury, his left eye visual acuity was 6/24 with pinhole correction of 6/7.5. The corneal abrasion had resolved completely but the tear film was unstable showing a decreased tear break up time less than 10 seconds. Moxifloxacin and atropine was discontinued, while preservative free lubricants were continued. On follow-up one week later visual acuity in the left eye was 6/9 (Figure 3). The pupil still had partial residual effects of atropine. Subsequently patient was lost to follow-up.

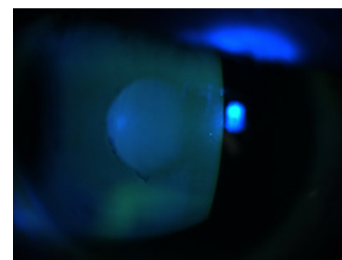

Figure 3 Left eye after 1 week with fluorescein staining.

Discussion

Ocular trauma resulting from bird attacks is rare in medical literature but not necessarily uncommon.³ The incidence of such injuries still remains unknown. Previous literature has showed examples of eye injuries caused by wild birds like the common myna,⁴ sparrows,⁵ owls,^{6,7} and even an ostrich.⁸ Many of these injuries resulted in severe ocular trauma requiring surgery. Domestic birds such as roosters and hens have also been reported as culprits of serious eye injuries, like a ruptured globe in a 2 year old girl⁹ and penetrating injury resulting in uniocular blindness in a six year old boy.¹⁰ Bird attacks can occur even without provocation as seen in a case series of attacks on joggers passing by.¹¹ A recent study conducted by the National University of Singapore suggests that the current population density of the Black-naped Oriole is approximately 0.119 birds per hectare. To put it into perspective, urban areas in Singapore such as Hougang (13.93km²) and Yishun (21.24km²) will have approximately 166 birds and 253 birds respectively.¹²

This case report aims to highlight the potential dangers posed by common urban birds. When the bird species was narrowed down to the Black-naped Orioles, a literature review was done. However, it did not reveal any known zoonotic diseases transmitted by Black-naped Orioles or provide any information of the microorganisms that reside on the bird's beak. The bird has been documented to feed on fruits, nectar, and insects. Known examples of common fruits include mango, banana, papaya, and star fruit. They have also been seen to feed on plant species like *Acacia auriculariformis*, *Ptychospermamacarthurii*, *Cinnamominers*, *Pithecellobiumdulce*, *Azadirachtaindica*, *Morindacitrifolia*, *Syzygiumgrande*, *Ficus* spp., *Campospermaauriculatum*, *Raphidophorakorthisii*, *Gnetumgnemon*, *Macaranga* spp., *Vitex pubescens*, and *Passiflorafoetida*. The orioles will feed on nectar from flowers such as the *Erythrina variegata* and *Callistemon* sp. Their diet of insects includes grasshoppers, alate termites, caterpillars, mantids, and pupae.^{12–14} There has been no research available that isolated specific microorganisms from the Black-napedorioles beaks.

However, there have been studies that showed *Pseudomonas aeruginosa* growing from laboratory cultures of grasshoppers.¹⁵ Microbiological specimens were not taken from the patient at the time of presentation as there were no signs of infection. However, as the possibility of a *Pseudomonas* infection cannot be ruled out, it would be prudent to cover bird-related ocular eye injuries with topical prophylactic antibiotics. Studies have shown the vast majority of *Pseudomonas aeruginosa* strains are susceptible to ciprofloxacin (a fluoroquinolone).¹⁶ Using this information, the treatment plan for this patient included the use of a topical fluoroquinolone such as moxifloxacin, which was readily available in our hospital formulary.

Conclusion

Our patient was attacked by a Black-naped Oriole (*Orioluschinensis*), commonly found in Singapore and many parts of Asia. This case shows the importance of awareness among the public when encountering wild birds that have adapted to the urban setting. Although the microorganisms harboured in the Black-naped Oriole

are not well-known, in our case the use of a fluoroquinolone eye drop was adequate enough for microbial coverage.

Funding

None.

Acknowledgments

None.

Conflicts of interest

The authors declare that there was no conflict of interest.

References

1. Wang LK. Singapore Biodiversity. In: Ng PKL, Corlett R, Tan HTW, editors. *An Encyclopedia of the Natural Environment and Sustainable Development*. Singapore: Didier Millet; 2011. p. 399–401.
2. Wang LK, Hails CJ. An annotated checklist of birds of Singapore. *Raffles Bull Zool*. 2007;15:1–179.
3. Hunt L. Birds and ocular problems. *Insight*. 1996;21:24–25.
4. Abdulla HA, Alkhalifa SK. Ruptured globe due to a bird attack. *Case Rep Ophthalmol*. 2016;7(1):112–114.
5. Collin JR. Ocular perforating injury caused by a sparrow. *Br Med J*. 1975;3(5982):520–521.
6. Leifert D, Haeffliger IO, Prunte C. Imitation of typical birdcall causes ocular perforation by a tawny owl attack. *Arch Ophthalmol*. 2004;122(10):1556–1557.
7. Kuhl W. Eye injuries caused by birds. *Klin Monatsbl Augenheilkd*. 1970;157(6):810–815.
8. Chaudhry IA, Al-Sharif AM, Hamdi M. Severe ocular and periocular injuries caused by an ostrich. *Br J Ophthalmol*. 2005;89(2):250–251.
9. Kronwith SD, Hankin DE, Lipkin PH. Ocular injury from a rooster attack. *Clin Pediatr*. 1996;35(4):219–220.
10. Ayanniyi AA, Monsudi KF, Danfulani M, et al. Uniocular blindness in a six-year-old boy following penetrating eye injury from a domestic hen peck. *JRSM Short Rep*. 2013;4(2):9.
11. Itin P, Haenel A, Stalder H. From the heavens, revenge on joggers. *N Engl J Med*. 1984;311(26):1703.
12. Tan D. A quantitative survey of avian population densities in a heterogeneous tropical urban landscape. *Raffles Bull Zoo*. 2016;132:95–104.
13. Strange M. *Tropical birds of Southeast Asia*. Hong Kong: Periplus Editions; 2000. p. 49.
14. Wells DR. *The birds of the Thai-Malay Peninsular Vol II*. London: Passerines, Christopher Helm; 2007. p. 75–78.
15. Bucher GE, Stephens JM. A disease of grasshoppers caused by the bacterium *Pseudomonas aeruginosa* (Schroeter) Migula. *Can J Microbiol*. 1957;3(4):611–625.
16. Lomholt JA, Kilian M. Ciprofloxacin susceptibility of *Pseudomonas aeruginosa* isolates from keratitis. *Br J Ophthalmol*. 2003;87(10):1238–1240.