

# Nasal strut extrusion

**Keywords:** nasal strut, extrusion, rhinoplasty, material, nasal tip

## Clinical images

A 51-year-old female patient with a history of rhinoplasty practiced by an aesthetic doctor 1 year ago. Patient reports that before the extrusion of the plastic material shown in Figure 1, she presented pain in the nasal tip, erythema, fever and pruritus. The examination showed extrusion of plastic material through the nasal tip, edema, erythema and secretion at the exit site of the nasal post

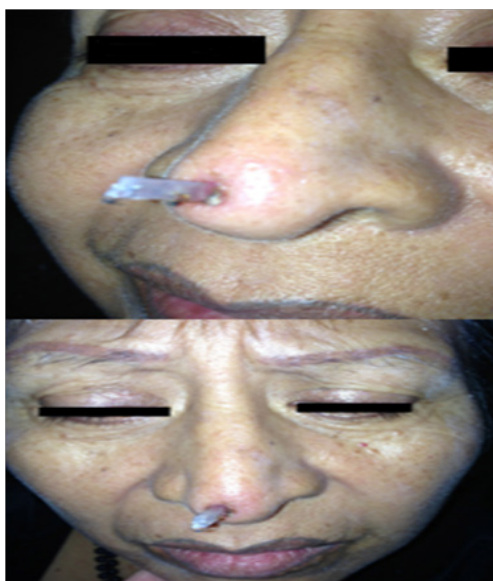

**Figure 1** Extrusion of the plastic material through the nasal tip.

Volume 5 Issue 1 - 2017

Julio Palacios Juárez,<sup>1</sup> Jesús Morales Maza,<sup>2</sup> Jessica E Figueroa Estrada,<sup>3</sup> Diego Colin Vega,<sup>4</sup> Ludivina A Cortés Martínez,<sup>5</sup> Mauricio Zúñiga Zamora,<sup>6</sup> Cristian B Castro Jadan<sup>6</sup>

<sup>1</sup>Department of Plastic and Reconstructive Surgery, Hospital Regional de Alta Especialidad de Ixtapaluca, Mexico

<sup>2</sup>Department of Surgery, Instituto Nacional de Ciencias Médicas y Nutrición Salvador Zubirán, Mexico

<sup>3</sup>American British Cowdray Medical Center, Santa Fé, Mexico

<sup>4</sup>Department of Plastic and Reconstructive Surgery, Hospital General de México, Mexico

<sup>5</sup>Department of Anesthesiology, Hospital Angeles Lomas, Mexico

<sup>6</sup>Department of Surgery, Hospital Regional de Alta Especialidad de Ixtapaluca, Mexico

**Correspondence:** Julio Palacios Juárez, Department of Plastic and Reconstructive Surgery, Hospital Regional de Alta Especialidad de Ixtapaluca, Carretera Federal México-Puebla Km 34.5, Ixtapaluca, Mexico, Email drpalacios.cirplast@icloud.com

**Received:** October 17, 2017 | **Published:** October 18, 2017

## Acknowledgements

None.

## Conflict of interest

The author declares no conflict of interest.