

Idiopathic aneurysm of the pulmonary artery trunk. case report

Summary

The pulmonary artery aneurysm (AAP) are uncommon, if they break they have high mortality that's why they identification and stratification is necessary. They can be acquired, congenital and rarely idiopathic. Its clinic spectrum comes since asymptomatic with an accidentally discovery in the chest X-ray, dyspnea, hemoptysis, chest pain or sudden death in case of rupture. It reports the sixty-two years woman case, with an incidental diagnostic of Pulmonary Artery Aneurysm of idiopathic etiology and its diagnostic and therapeutic approach.

Keywords: pulmonary artery aneurysm, idiopathic, tomographic angiography

Volume 9 Issue 4 - 2017

Luis Lopez Luis Rey,¹ Gutiérrez Galvan Marai Xochitl,¹ Sarmiento Muñoz Victor Ignacio,¹ Gonzalez Ortiz Horacio,² Hernández-González Martha Alicia²

¹Department of Cardiology, High Specialty Medical Unit Baj

²Head of Health Research Division, Medical Unit of High Specialty No. I Hospital of Specialties National Medical Center, Mexico

Correspondence: Martha Alicia Hernández González, Head of Health Research Division, High Specialty Medical Unit No. I Hospital of Specialties National Medical Center, IMSS. Leon, Guanajuato, Mexico, Tel (52) 477 7174800, Email Martha.hernandezg@imss.gob.mx

Received: August 04, 2017 | Published: August 16, 2017

Clinical case

Sixty-two years woman, hypertensive, without any other precedent. Asymptomatic, in functional class I of the NYHA. Ingress by an accidentally discovery in thorax radiography of volume increase in the pulmonary cone. It feel Thrill in the 2^o left intercostal space in parasternal line, mate the percussion of 2cm of diameter, mesotelesystolic murmur in the pulmonary focus, of soft tonality, intensity III/VI, without irradiations, with 2^o firm sound; normal peripheral pulses, no cyanosis nor digital clubbing. The rest of the exploration is normal.

Chest x-ray without cardiomegaly, with prominent pulmonary artery cone; Electrocardiogram in sinus rhythm, normal; Transthoracic echocardiogram with aneurysmal dilatation of the pulmonary artery trunk (TAP), maximum diameter of 60mm, extending to the emergency of the left branch with a diameter of 37mm, pulmonary artery systolic pressure of 30mmHg, wall thickness of the right ventricle of the right ventricle 10mm without pulmonary valvular pathology; In the Angiotomography the TAP dilatation of 58/67/63mm is corroborated, in the proximal, mid and distal segments, extending to the left main branch with a diameter of 35mm. Tests of renal, hepatic and thyroid function were normal; Autoimmune markers (antinuclear antibodies, anti-Sm antibodies and anti-DNA antibodies), antistreptolysin O, rheumatoid factor, VDRL and C-reactive protein, all of them were negative; Serology for Rubella, Toxoplasma, Mononucleosis, Brucella, Chlamydia, Aspergillus fumigatus and Candida were negative; Negative blood culture; Tumor markers Ca 19-9, Ca 125, Carcinoembryonic Antigen and Alpha Fetoprotein were normal. The existence of vasculitis or Marfan syndrome was dismissed, so it was concluded that it is idiopathic. Only medical surveillance is decided. The patient remained asymptomatic and unchanged in the TAP dimensions by echocardiogram at three months of follow-up.

Discussion

Pulmonary artery aneurysms (AAP) are rare, 1 per 14,000 autopsies, where the prognosis is fatal in the event of rupture. The

normal upper limit of the TAP diameter is 28mm and the interlobar artery 17mm; 40mm is considered an aneurysm and its most frequent location is in the TAP with or without involvement of the main branches, or with extension to the left branch.^{1,2}

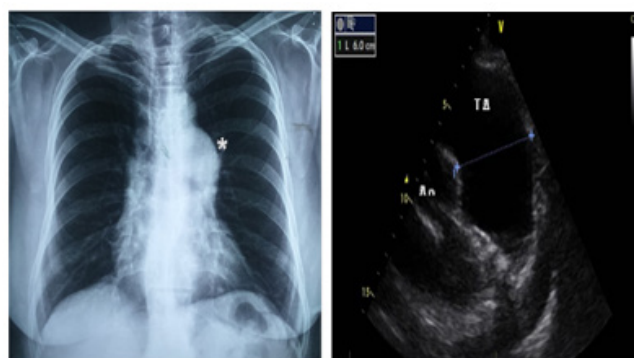

Figure 1 X-Ray and Echocardiography image correlation.

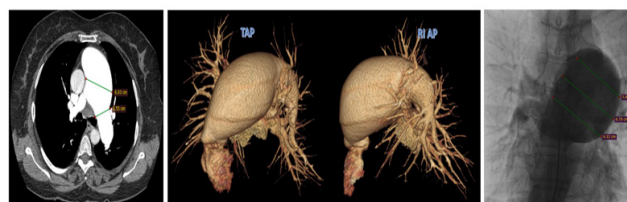

Figure 2 Angiotomography 3D reconstruction and angiogram correlation. Pulmonary trunk of 60mm and left artery pulmonary 35mm.

Its etiology is divided into congenital, acquired (connective tissue diseases, infections and trauma) and a small percentage is diagnosed by exclusion as idiopathic. The clinical spectrum may be asymptomatic as a casual finding, or present with dyspnea, hemoptysis and chest pain.³ The complications that may occur are the compression of nearby structures (bronchus or left coronary artery), intraarterial thrombosis, dissection or rupture of AAP where its most evident clinical manifestation is massive hemoptysis or sudden death.¹

Surgery is indicated when there is a history of hemoptysis that speaks of dissection or rupture, or when the diameter of the pulmonary artery is greater than 60mm. There are still controversies regarding conservative treatment. It is generally accepted to correct the underlying cause, but in the idiopathic asymptomatic subject like this case, only medical surveillance with emphasis in the measurement of the diameter of the pulmonary artery by echocardiography, twice a year, is necessary.⁴

Conclusion

Idiopathic AAPs are very rare, it is generally accepted that in asymptomatic patients with a diameter of less than 60mm, normal pulmonary pressure, absence of congenital or acquired shunts proved by echocardiogram are considered low-risk and conservative behavior is chosen, as was our case.

Acknowledgments

The authors acknowledge to Ramon Humberto Solorio Hernández, his writing assistance, technical editing and language editing.

Conflicts of interest

Author declares there no conflicts of interest.

Funding

None.

References

1. Hayoun C, Alonso Charterina S, Sanchez-Nistal MA. Aneurismas de la arteria pulmonar: Aportacion de la TCMD en el diagnóstico diferencial y complicaciones. *SERAM*, S-0766. 2012.
2. Martinez-Quintana E, Rodriguez-Gonzalez Gomez-Guindal JA, Junquera-Rionda P. Aneurisma idiopatico de la arteria pulmonar principal en paciente joven, *Radiologia*. 2010; 52:255–257.
3. Moreno R, Calvo L, García E, et al. Hipertrofia septal severa: ¿es necesariamente una contraindicacion para la implantacion transcater de prótesis de Edwards-Sapien?, *Rev Esp Cardiol*. 2010;63:241–242.
4. Palma-Nieto JC, Anton-Martinez J, Ramos-del Amo VM, et al. Aneurisma de la arteria pulmonar. *Presentacion de un caso*, *Rev Esp Cardiol*. 1999;52:148–150.